PUBIC

HAIR



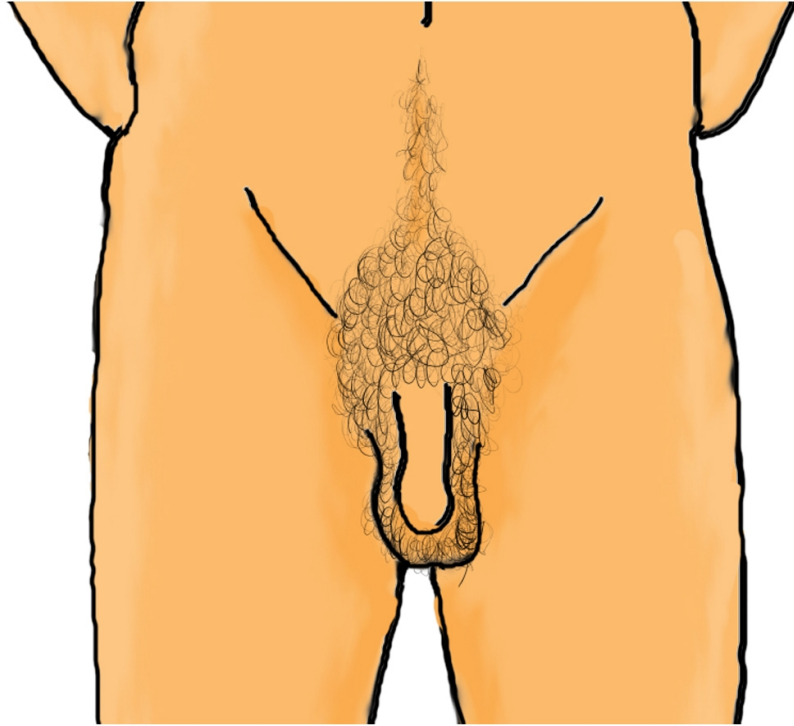

PUBIC HAIR



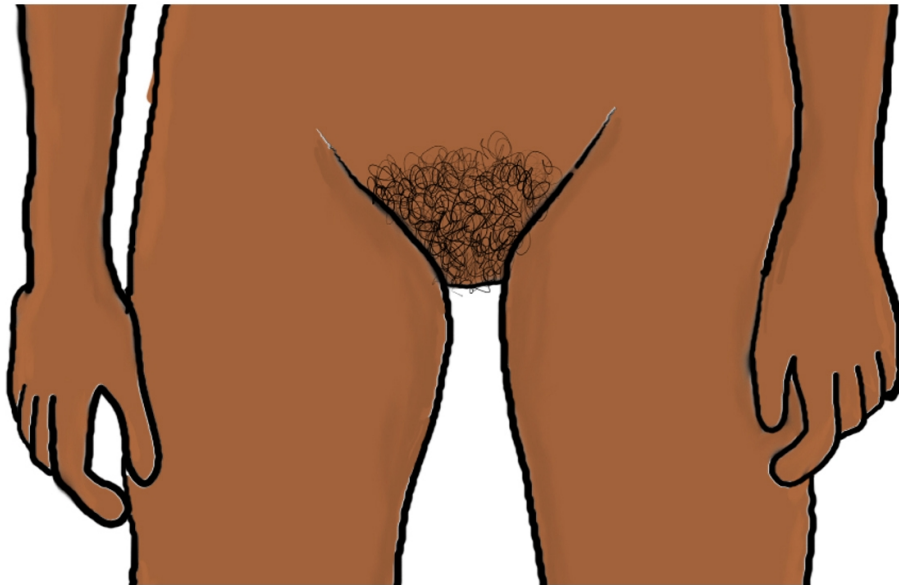

NIPPLES

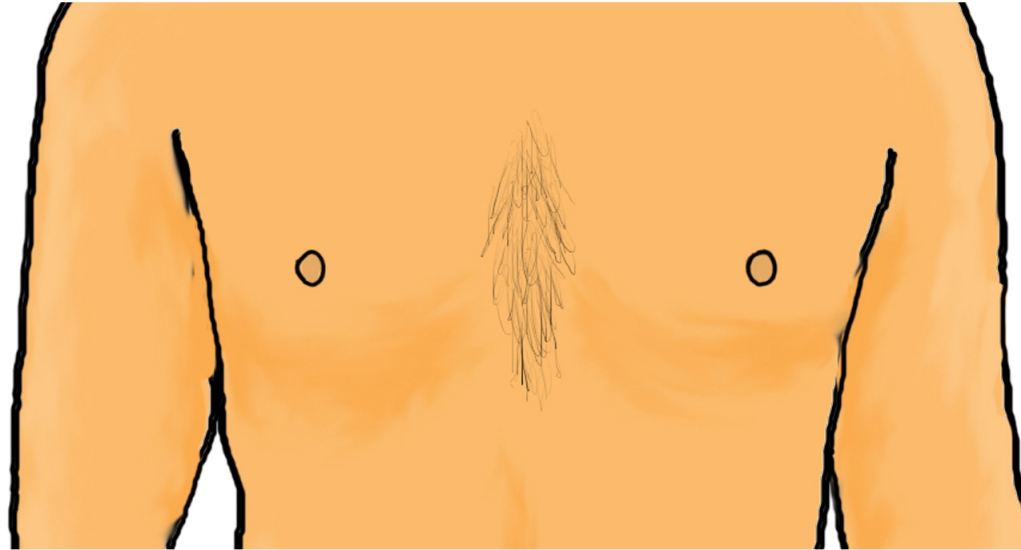

NIPPLES



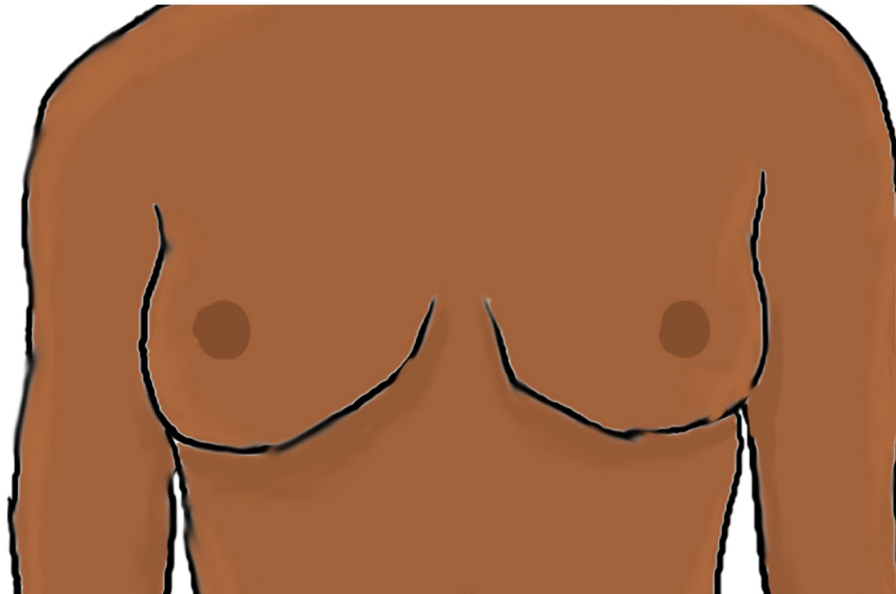

ELBOWS

ELBOWS



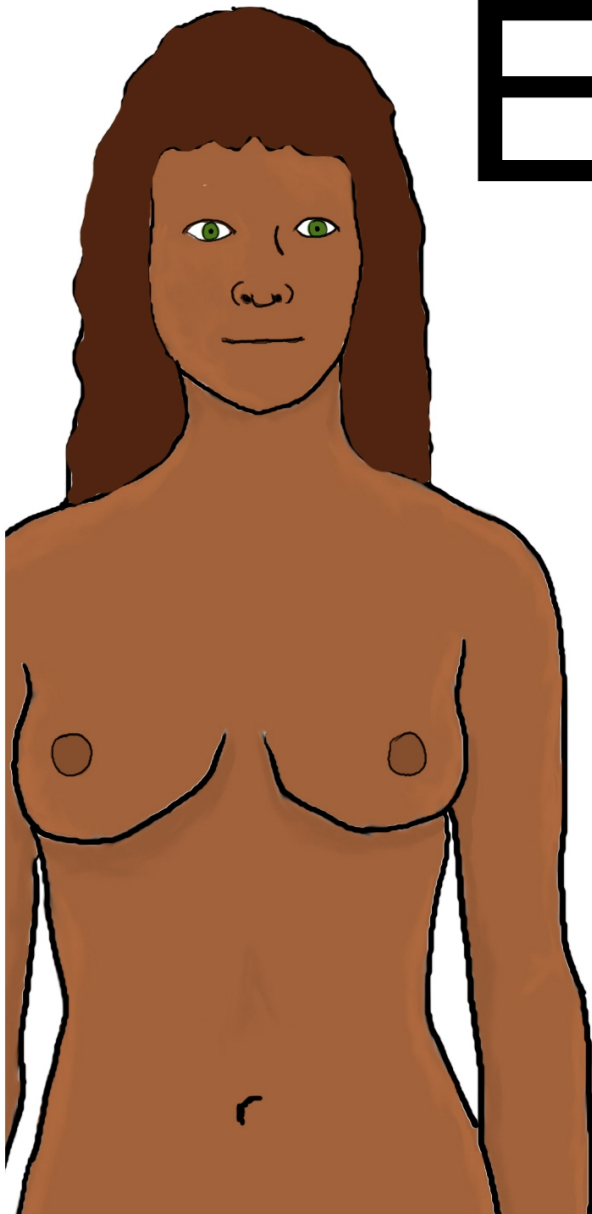

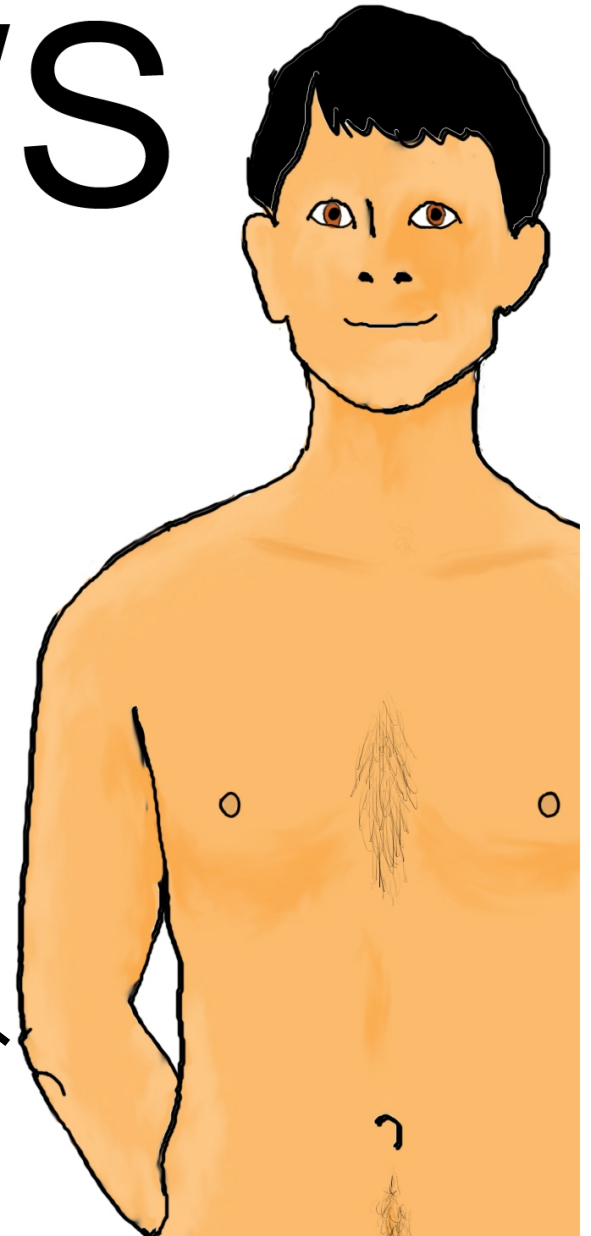

NAVEL



NAVEL

OVARIES



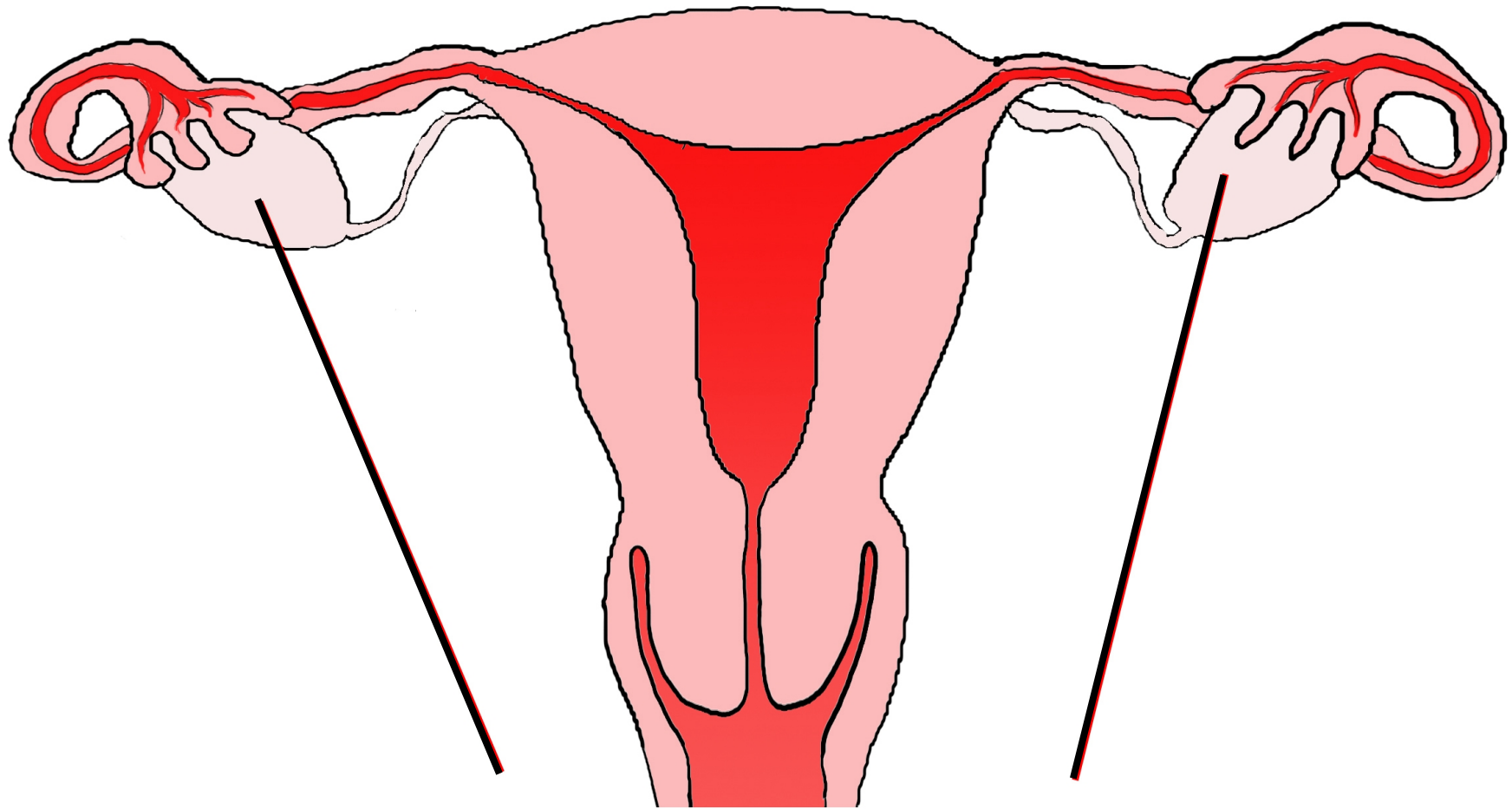

OVARIES

PENIS



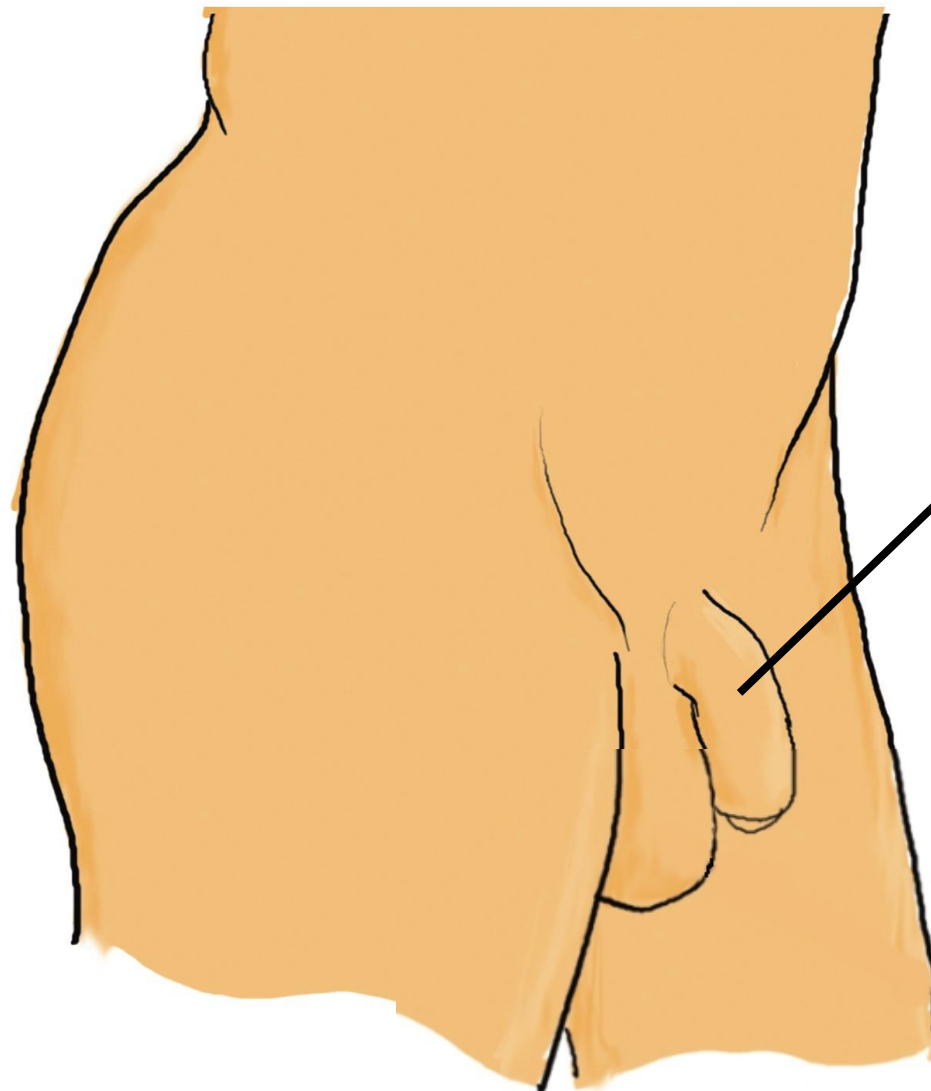

PENIS

SCROTUM



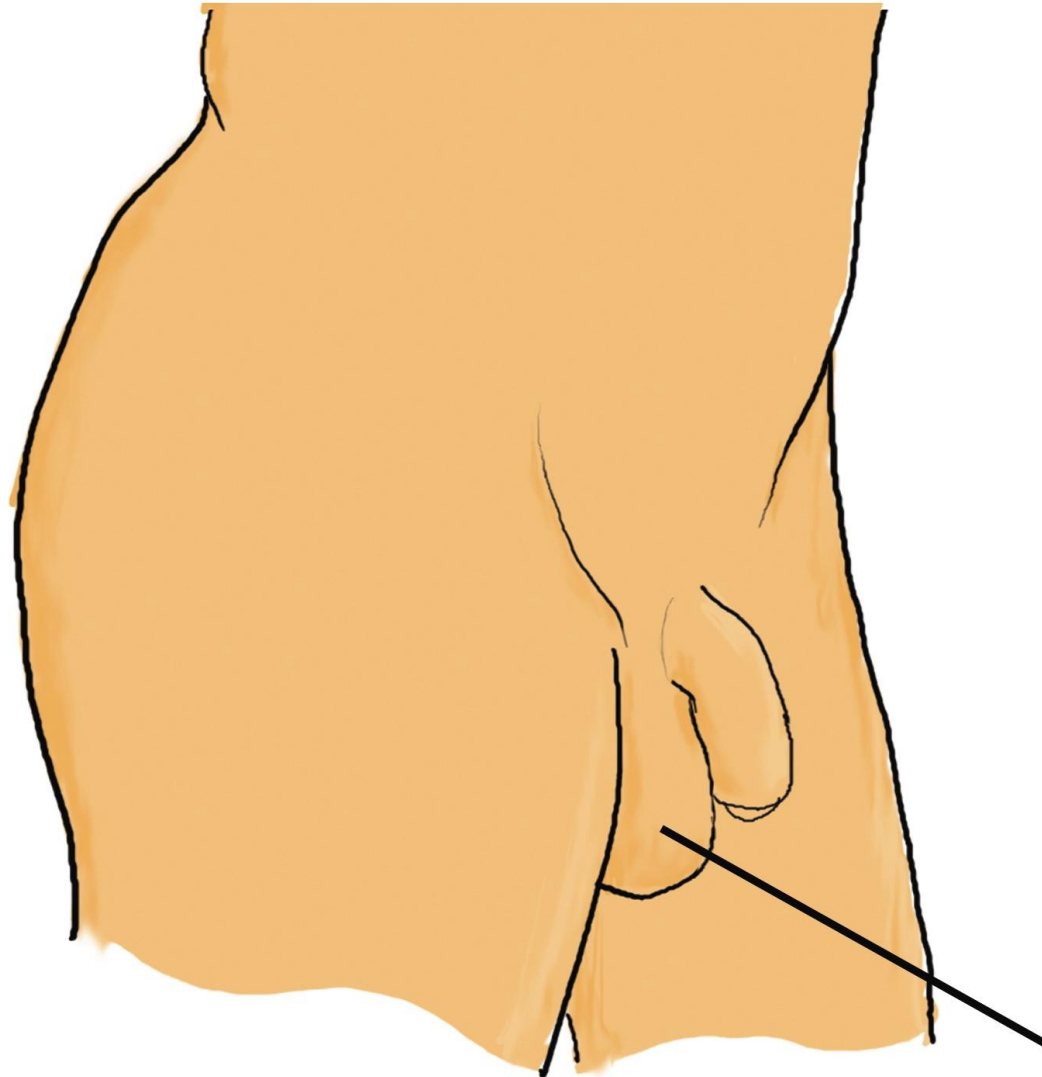

SCROTUM

TESTICLES



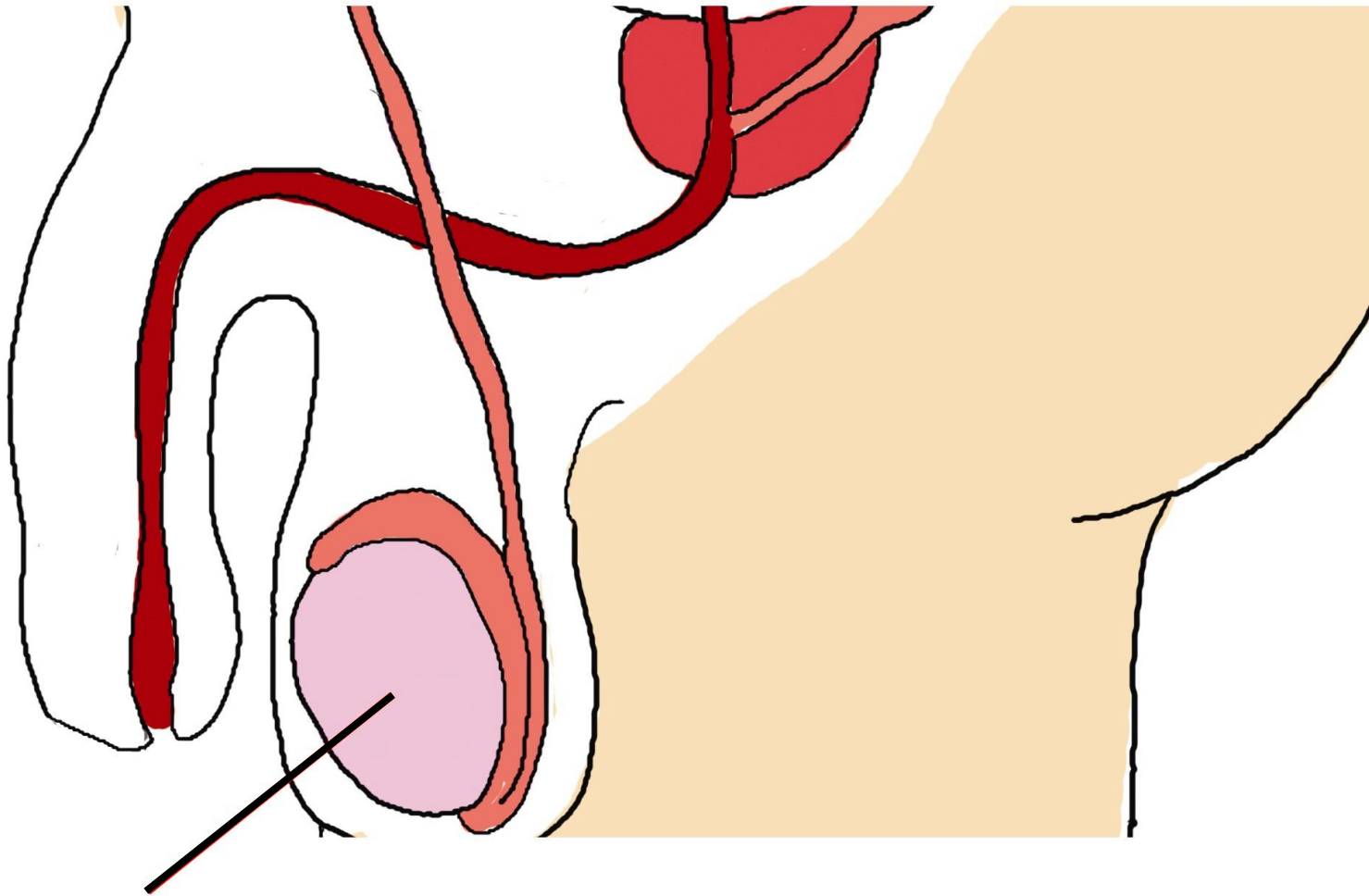

TESTICLES

UTERUS



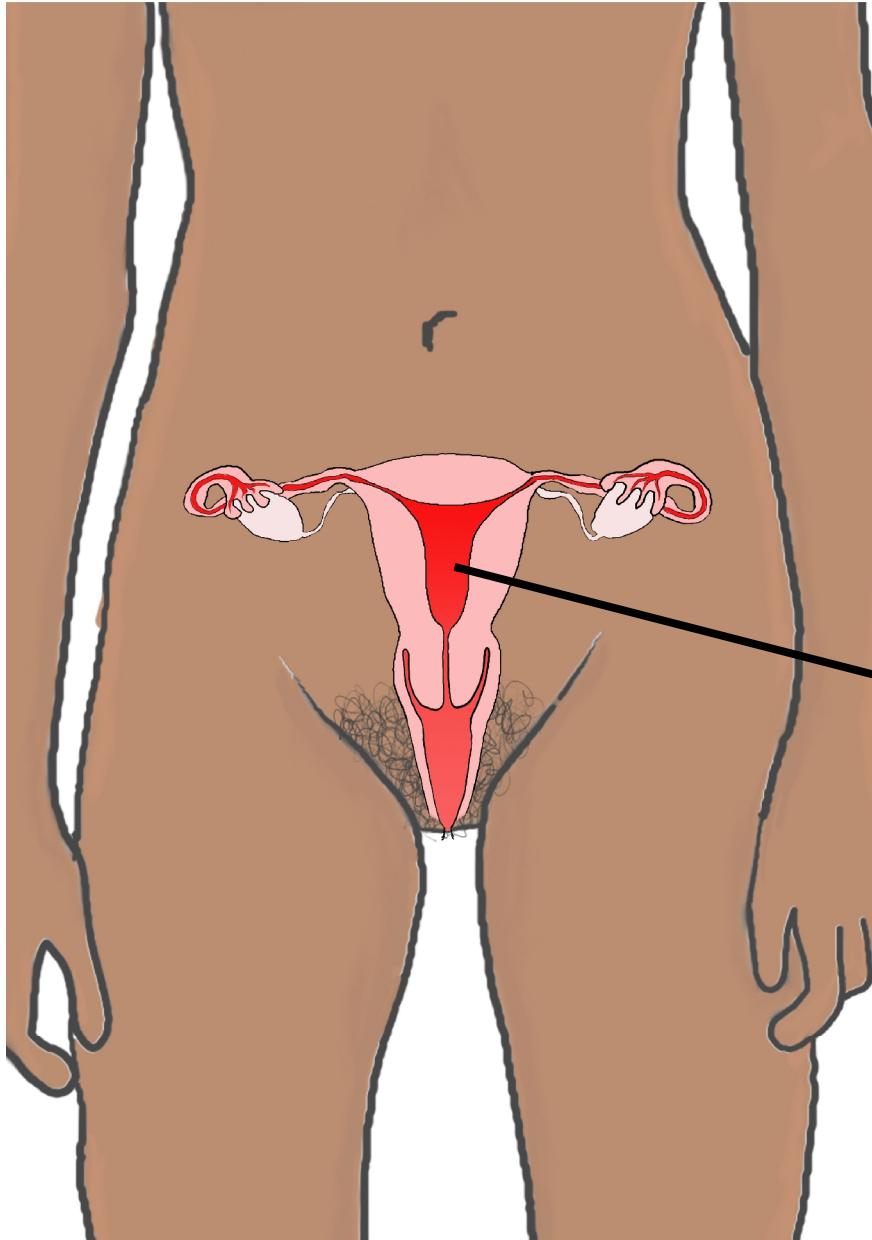

UTERUS

VAGINA

VAGINA



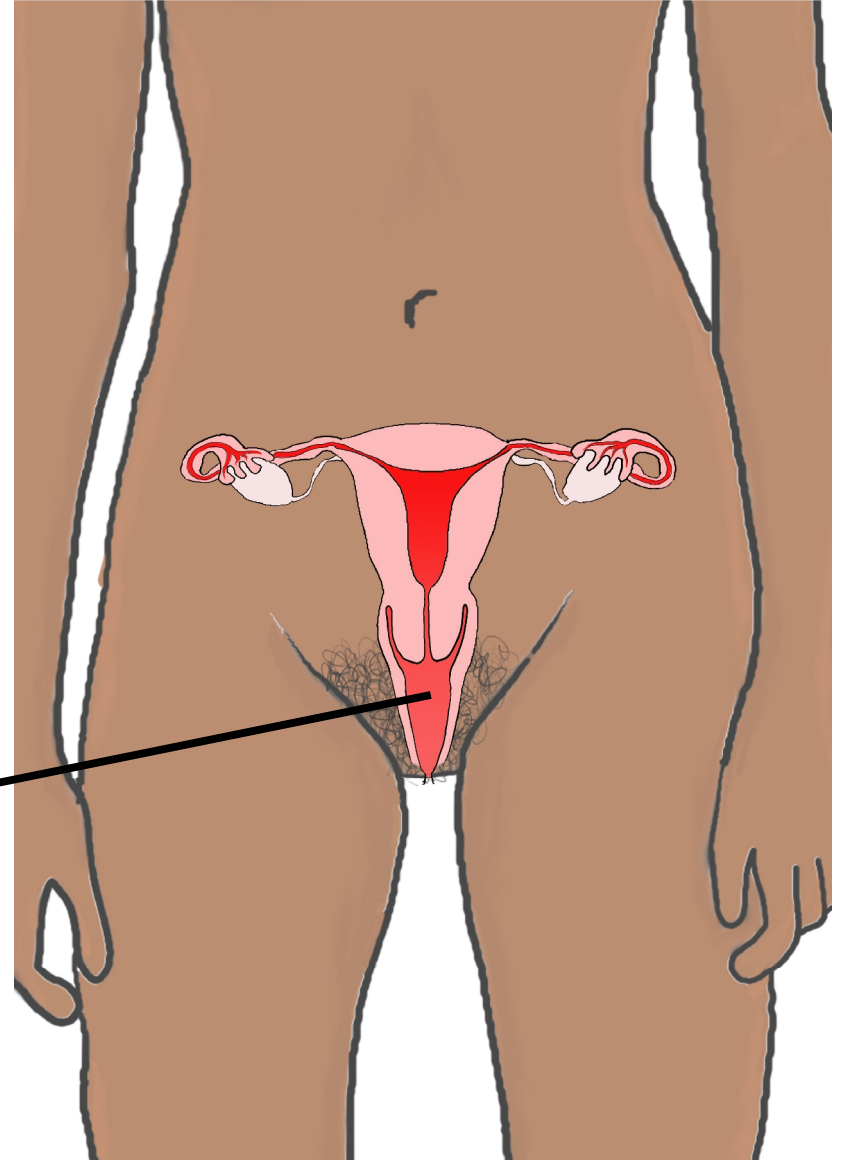

CLITORIS
VULVA

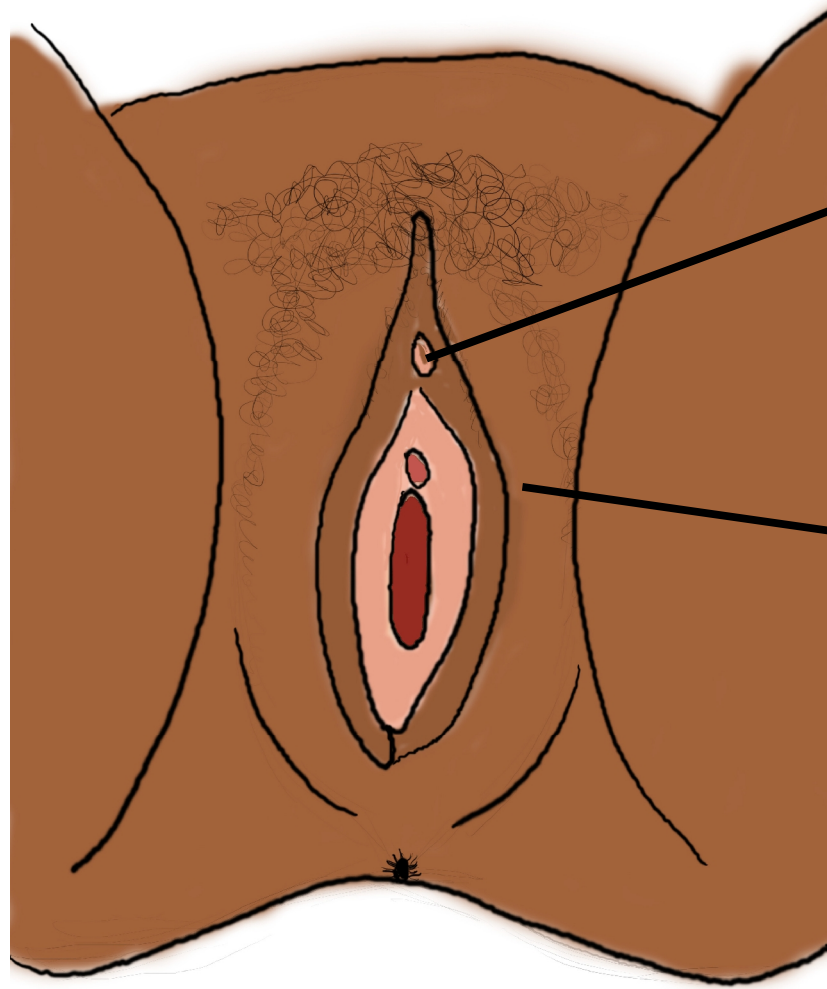

CLITORIS

VULVA

The external genitals of the female are collectively known as the **vulva**.
The term *vagina* is often used to refer to the female genitals, even though the vagina is internal.

Body Parts Summary - Female

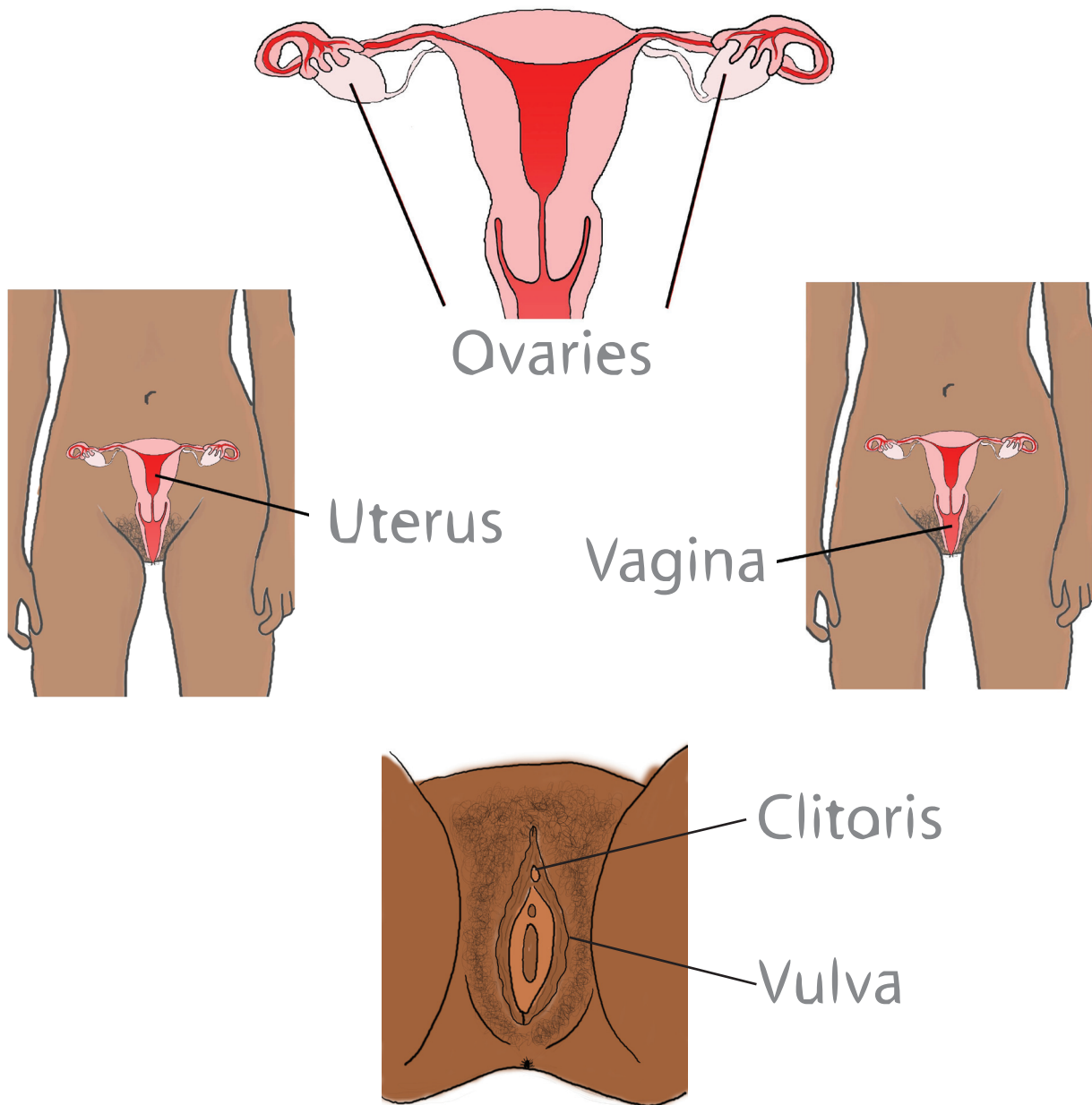

The external genitals of the female are collectively known as the **vulva**
The term *vagina* is often used to refer to the female genitals, even though the vagina is internal

Body Parts Summary - Male



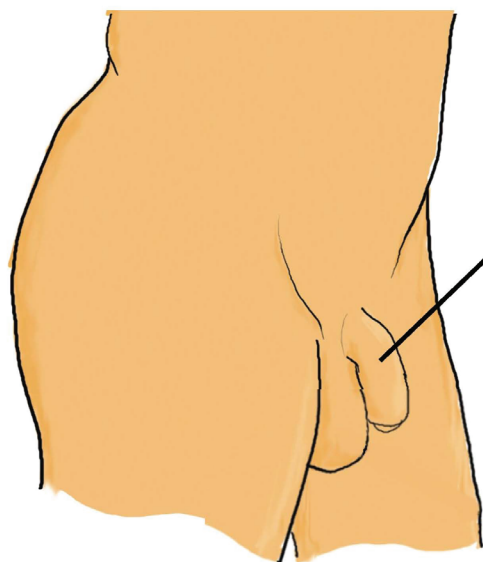

Penis



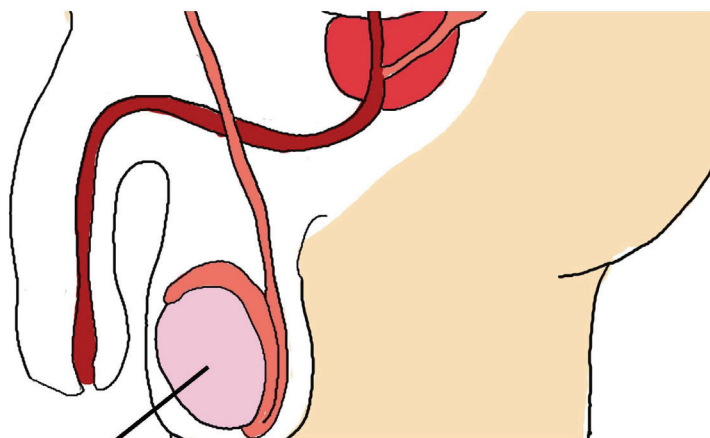

Testicles



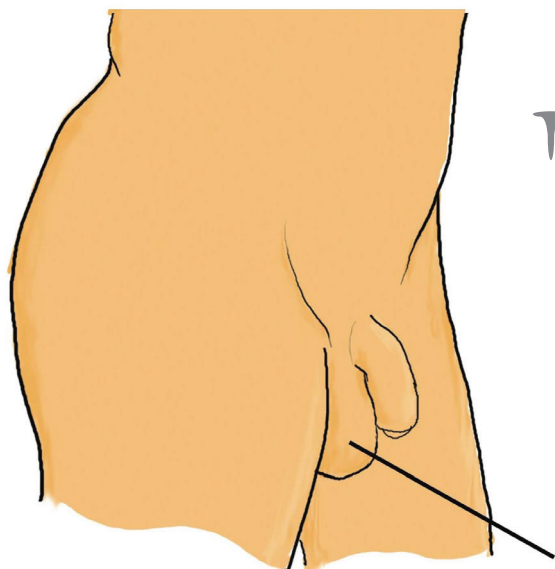

Scrotum